

CORRECTION

Open Access



# Correction: Stable elastic nail application with poller K-wire for Irreducible distal radius metaphyseal-diaphyseal Junction fractures in preadolescents: a new operative technique

Levent Horoz<sup>1\*</sup>, Mehmet Fevzi Cakmak<sup>1</sup> and Cihan Kircil<sup>1</sup>

**Correction:** BMC Musculoskelet Disord 25, 228 (2024)  
<https://doi.org/10.1186/s12891-024-07358-5>

Following the publication of the original article [1], In the Patients and methods section of the article, under the subheading “Study population” the date range in the sentence “Between 2019 and 2022, 87 pediatric DRDMJ fractures were admitted to our clinic.” was given incorrectly. The correct sentence should be “Between 2020 and 2022, 87 pediatric DRDMJ fractures were admitted to our clinic.”

Moreover, the date in the flow chart of the patients in Fig. 1 was given incorrectly as 2019 and 2022 and should have been “2020-2022”. The flow chart with the correct date has been included below.



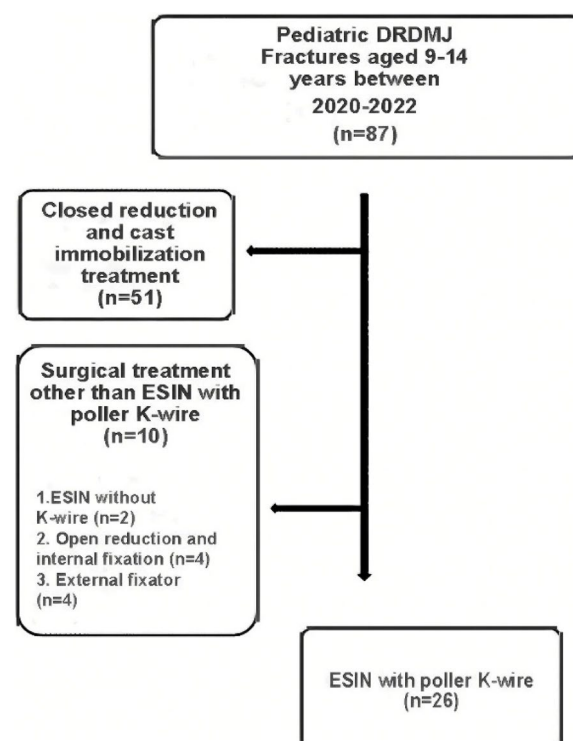

**Fig. 1** Flowchart of the patients who met inclusion criteria for the study

The original article can be found online at <https://doi.org/10.1186/s12891-024-07358-5>.

\*Correspondence:

Levent Horoz  
levent.horoz@ahievran.edu.tr

<sup>1</sup> Faculty of Medicine Orthopedics and Traumatology Clinic, Kırşehir Ahi Evran University, Kırşehir, Turkey



© The Author(s) 2025. **Open Access** This article is licensed under a Creative Commons Attribution 4.0 International License, which permits use, sharing, adaptation, distribution and reproduction in any medium or format, as long as you give appropriate credit to the original author(s) and the source, provide a link to the Creative Commons licence, and indicate if changes were made. The images or other third party material in this article are included in the article's Creative Commons licence, unless indicated otherwise in a credit line to the material. If material is not included in the article's Creative Commons licence and your intended use is not permitted by statutory regulation or exceeds the permitted use, you will need to obtain permission directly from the copyright holder. To view a copy of this licence, visit <http://creativecommons.org/licenses/by/4.0/>. The Creative Commons Public Domain Dedication waiver (<http://creativecommons.org/publicdomain/zero/1.0/>) applies to the data made available in this article, unless otherwise stated in a credit line to the data.

The original article [1] has been updated.

Published online: 18 March 2025

#### Reference

1. Horoz L, Cakmak MF, Kircil C. Stable elastic nail application with poller K-wire for Irreducible distal radius metaphyseal-diaphyseal Junction fractures in preadolescents: a new operative technique. *BMC Musculoskeletal Disord.* 2024;25:228. <https://doi.org/10.1186/s12891-024-07358-5>.